DANDU SATHISH 08/11/2022 09:54:56

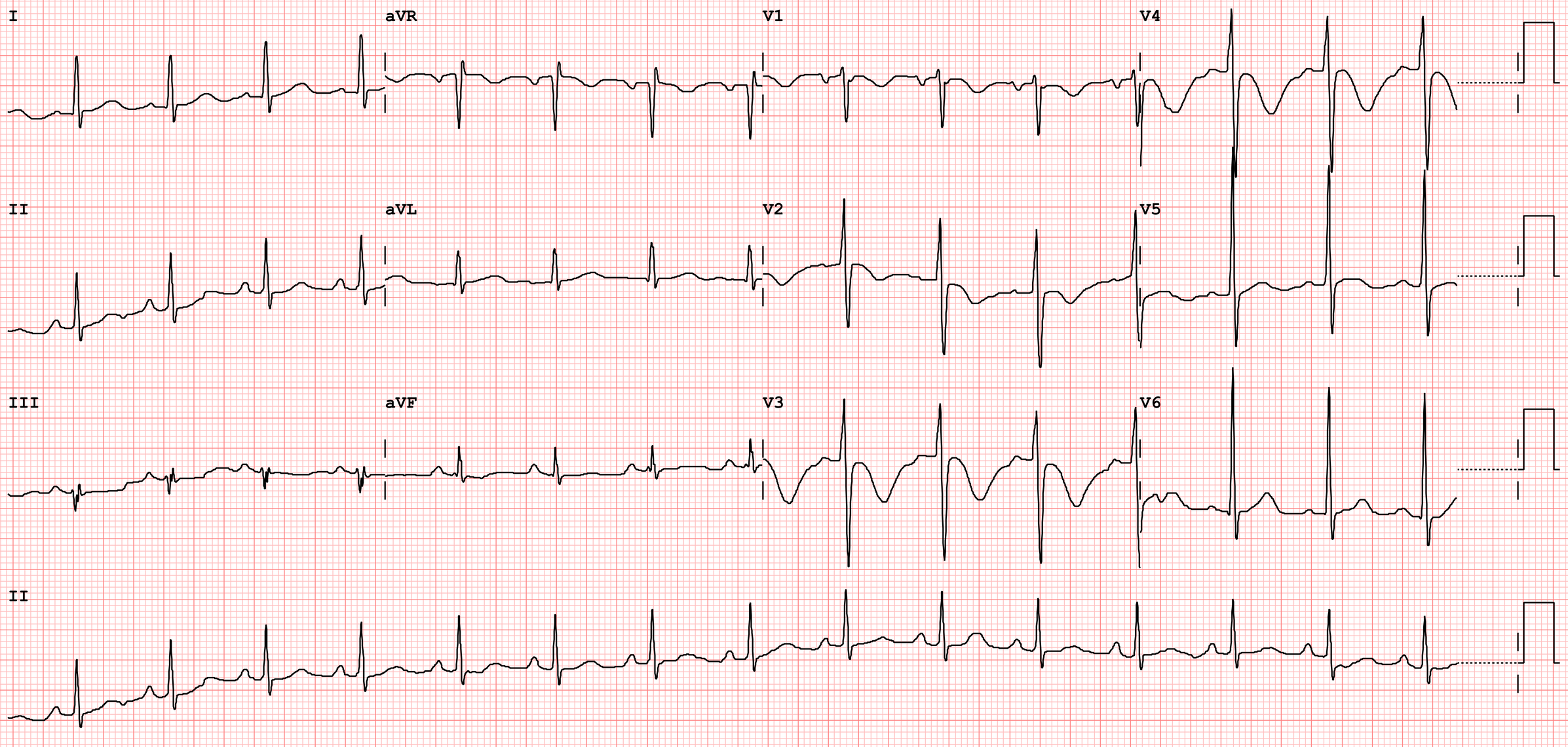
30 Years Male SRINIVASA HEART CENTRE,HNK,WGL.

Rate	94	. SINUS RHYTHM.....normal P axis, V-rate 50- 99
RR	638	. PROBABLE LEFT ATRIAL ENLARGEMENT.....P >50mS, <-0.10mV V1
PR	148	. POSTERIOR INFARCT, ACUTE (LCX).....ST<-0.1 V1-V3 or ST>.05 V7-V9
QRSD	101	. BASELINE WANDER IN LEAD(S) I,II,aVR,aVF,V5,V6
QT	382	
QTcB	478	
QTcF	444	
--AXIS--		
P	67	
QRS	16	
T	13	

- ABNORMAL ECG -

>>> Acute MI <<<

12 Lead; Standard Placement Unconfirmed Diagnosis



Device: Speed: 25 mm/sec Limb: 10 mm/mV Chest: 10.0 mm/mV F 60~ 0.15-150 Hz 100B CL P?